



# Equine Veterinarian Marie Michotte

Orthopedics & Sport medicine

Potaardeberg 55, 9820 Merelbeke - Tel: +32 476 74 86 40

BTW: BE1001120766 - IBAN: BE03001964491284 - BIC: GEBABEBB

## Examination

Examination date: 23/03/2026

<b>Horse</b>	Name: Take Away De Bornival Z	Studbook:
	Sexe: Mannelijk	Microchip number: 967000010511125
	Date of Birth: 21-04-2023	UELN: 056 015 Z56060423

**Inspection/palpation** No abnormalities.

### Heart/Lung Auscultation

**Before Lungeing:** Regular rithme, regular frequency (40 bpm), no murmur,

**After Lungeing:** Normal regular rhythm. Normal rate (124/min). Good recovery.

**Ophthalmoscopic exam** No abnormalities.

### Dynamic exam

**Walk** **Straight line:** No lameness

**Trot** **Straight line:** No lameness

**Trot** **Hard Circle Left:** No lameness

**Hard Circle Right:** No lameness

**Soft Ground** **Trot left:** No lameness

**Trot Right:** No lameness

**Canter left:** No lameness

**Canter right:** No lameness

**Flexion Tests** **LF fetlock:** OK

**RF fetlock:** OK

**LH hock/stifle:** OK

**RH hock/stifle:** OK

**LH fetlock** OK

**RH fetlock:** OK

**Diagnostic imaging:** This examination was performed by veterinarian Equine Ortho Vet Tim Samoy on 22/01/2025. The accuracy of this interpretation depends on the quality and quantity of the radiographs provided. We cannot be held responsible for any radiographic abnormalities that may be overlooked due to suboptimal image quality.

Radiographic examination:

Left front foot (LF): LM, DPr-PaDiO65°, DLPr-PaMDiO65°, DMPPr-PaLDiO65°: No significant radiographic abnormalities.

Right front foot (RF): LM, DPr-PaDiO65°, DLPr-PaMDiO65°, DMPPr-PaLDiO65°: No significant radiographic abnormalities.

Left front fetlock (LF): LM: No significant radiographic abnormalities.

Right front fetlock (RF): LM: No significant radiographic abnormalities.

Left hind fetlock (LH): LM, DPI: Small OC in sagital crest. No significant radiographic abnormalities.



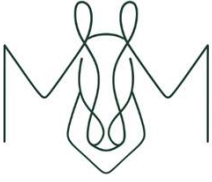

# Equine Veterinarian Marie Michotte

Orthopedics & Sport medicine

Potaardeberg 55, 9820 Merelbeke - Tel: +32 476 74 86 40

BTW: BE1001120766 - IBAN: BE03001964491284 - BIC: GEBABEBB

Right hind fetlock (RH): LM, DPI: No significant radiographic abnormalities.

Left hock (LH): LM, DL-PIMO, DM-PILO: No significant radiographic abnormalities.

Right hock (RH): LM, DL-PIMO, DM-PILO: No significant radiographic abnormalities.

Left stifle (LH): LM, Cd-Cr: No significant radiographic abnormalities.

Right stifle (RH): LM, Cd-Cr: No significant radiographic abnormalities.

**Conclusion:** Horse has a normal risk as Sport Horse

Kind regard,

MARIE MICHOTTE, DVM

Orthopaedics and sports medicine

[marie.michotte03@gmail.com](mailto:marie.michotte03@gmail.com)

+32(0)476748640